Blood vessels



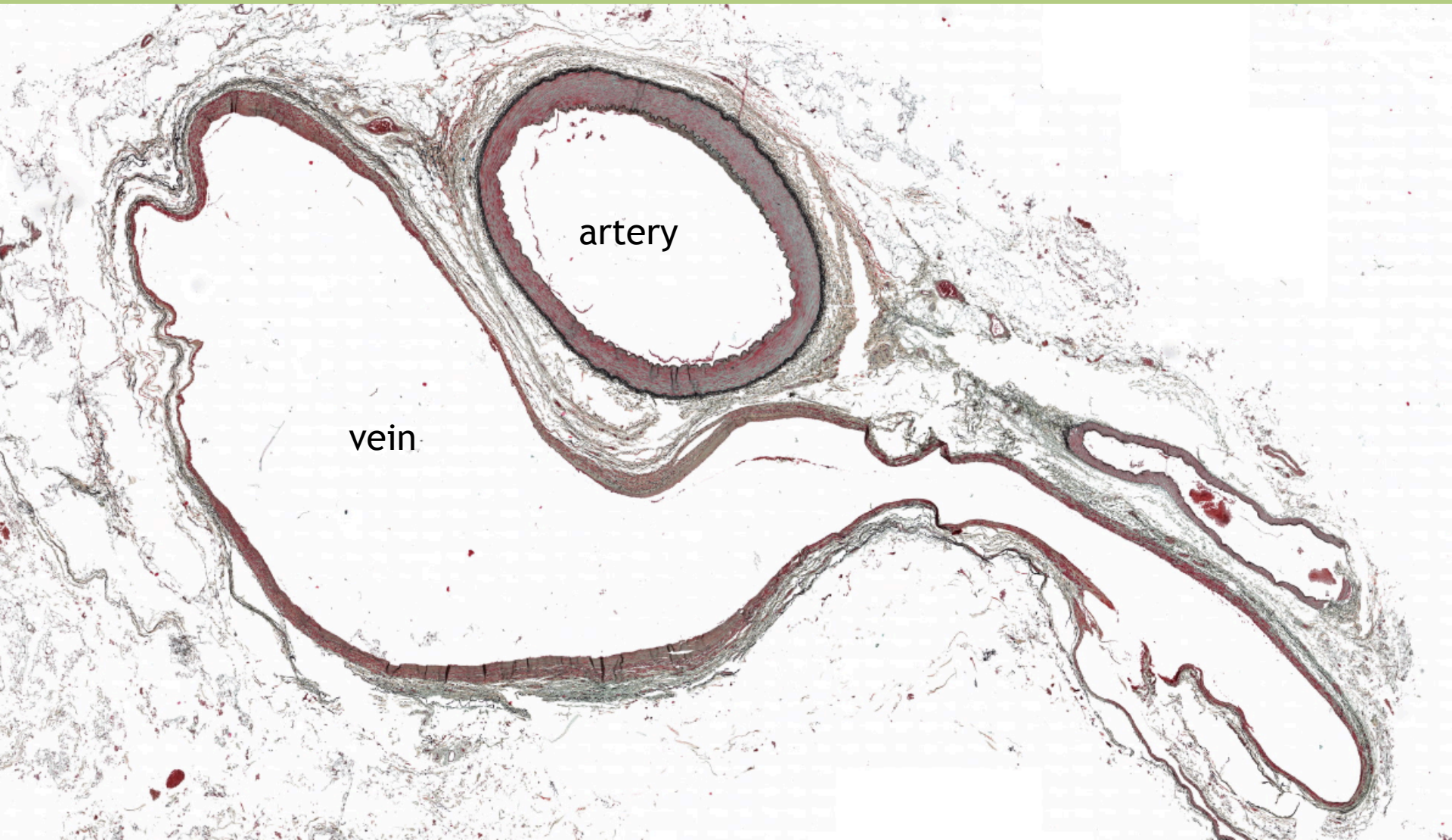

Layers of vascular wall

Tunica intima: *endothelial cells*

Tunica media: *circumferentially arranged layers of smooth muscles cells.* In arteries, this layer is relatively thick.

Tunica adventitia: *outermost connective tissue layer.* In veins, it is quite thick.

Types of vessels: elastic artery

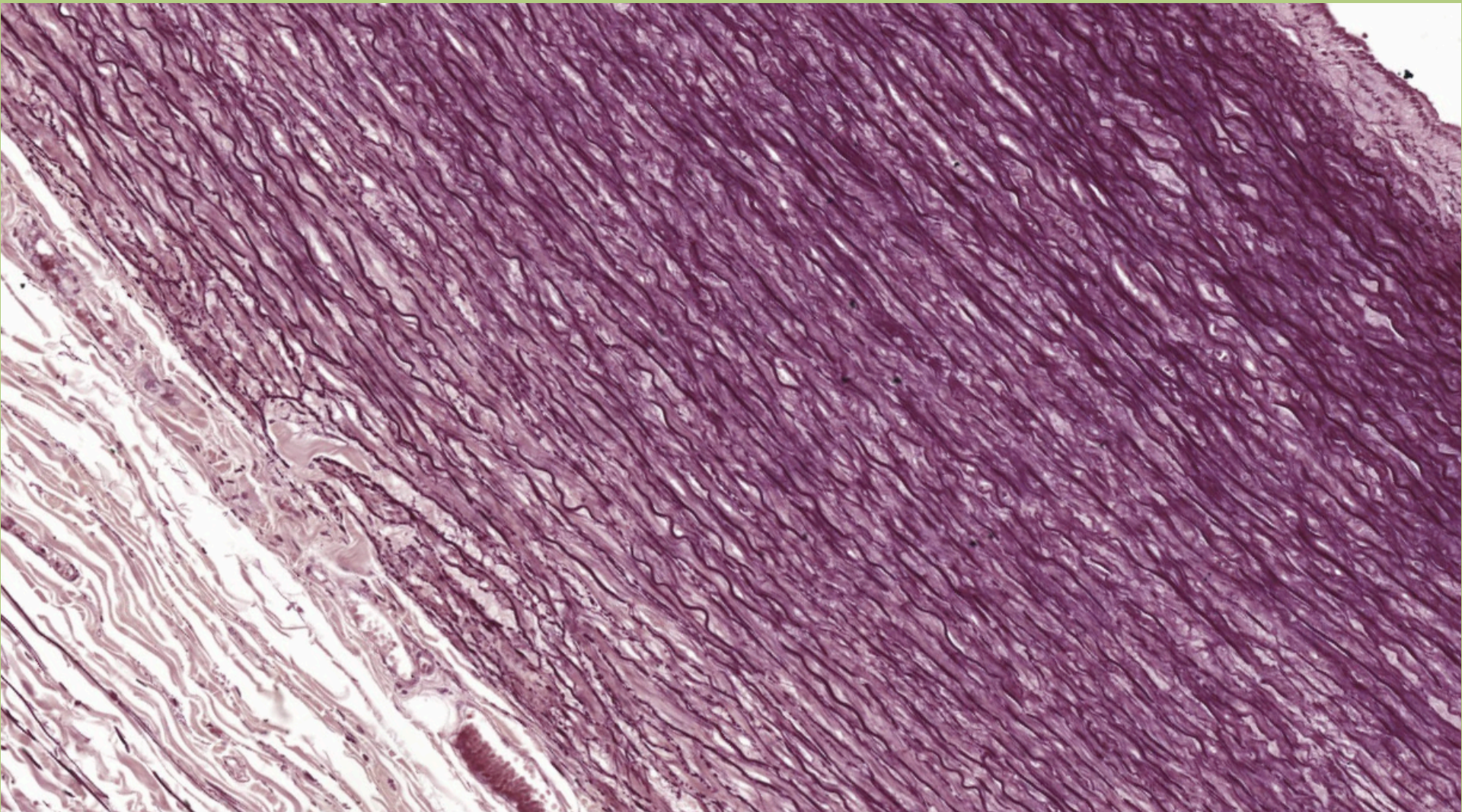

Aorta: the main and largest artery of the human body. Its tunica media is built up by elastic lamellae and smooth muscle cells.

Internal elastic membrane

Vasa vasorum

Muscular artery





Muscular artery

